

Automatic Tumor Segmentation Using Knowledge-Based Techniques

Matthew C. Clark, Lawrence O. Hall, Dmitry B. Goldgof, Robert Velthuizen,¹ F. Reed Murtagh¹, and Martin S. Silbiger¹

Department of Computer Science and Engineering

¹ Department of Radiology

University of South Florida

Tampa, Fl. 33620

hall@csee.usf.edu

ABSTRACT

A system that automatically segments and labels glioblastoma-multiforme tumors in magnetic resonance images of the human brain is presented. The magnetic resonance images consist of T1-weighted, proton density, and T2-weighted feature images and are processed by a system which integrates knowledge-based techniques with multi-spectral analysis. Initial segmentation is performed by an unsupervised clustering algorithm. The segmented image, along with cluster centers for each class are provided to a rule-based expert system which extracts the intra-cranial region. Multi-spectral histogram analysis separates suspected tumor from the rest of the intra-cranial region, with region analysis used in performing the final tumor labeling. This system has been trained on three volume data sets and tested on thirteen unseen volume data sets acquired from a single magnetic resonance imaging system. The knowledge-based tumor segmentation was compared with supervised, radiologist-labeled “ground truth” tumor volumes and supervised k-nearest neighbors tumor segmentations. The results of this system generally correspond well to ground truth, both on a per slice basis and more importantly in tracking total tumor volume during treatment over time.

Keywords: Knowledge-Based, Magnetic Resonance Imaging, Tumor Segmentation, Multi spectral Analysis, Region Analysis, Clustering, Unsupervised Classification

1 Introduction

Magnetic Resonance Imaging (MRI) has become a widely-used method of high quality medical imaging, especially in brain imaging where MRI's soft tissue contrast and non-invasiveness are clear advantages. An important use of MRI data is tracking the size of brain tumor as it responds (or doesn't) to treatment [1, 2]. Therefore, an automatic and reliable method for segmenting tumor would be a useful tool [3]. Currently, however, there is no method widely accepted in clinical practice for quantitating tumor volumes from MR images [4]. The Eastern Cooperative Oncology group [5] uses an approximation of tumor area in the single MR slice with the largest contiguous, well-defined tumor. Significant variability across observers can be found in these estimations, however, and such an approach can miss tumor growth/shrinkage trends [6, 2].

Computer-based brain tumor segmentation has remained largely experimental work. Many efforts have exploited MRI's multi-dimensional data capability through multi-spectral analysis [7, 8, 9, 10, 11, 12]. Artificial neural networks have also been explored [13, 14, 15]. Others have introduced knowledge-based techniques to make more intelligent classification and segmentation decisions, such as in [16, 17] where fuzzy rules are applied to make initial classification decisions, then clustering (initialized by the fuzzy rules) is used to classify the remaining pixels. More explicit knowledge has been used in the form of frames [18] or tissue models [19, 20]. Our efforts in [21, 22] showed that a combination of knowledge-based techniques and multi-spectral analysis (in the form of unsupervised fuzzy clustering) could effectively detect pathology and label normal transaxial slices intersecting the ventricles. In [23], we expanded this system to detect pathology and label normal brain tissues in partial brain volumes located above the ventricles.

Most reports on MR segmentation [24], however, have either dealt with normal data sets, or with neuro-psychiatric disorders with MR distribution characteristics similar to normals. In this paper, we describe a system that addresses the more difficult task of extracting tumor from transaxial MR images over a period of time during which the tumor

is treated. Each slice is classified as abnormal by our system described in [23]. Of the tumor types that are found in the brain, glioblastoma-multiformes (Grade IV Gliomas) are the focus of this work. This tumor type was addressed first because of its relative compactness and tendency to enhance well with paramagnetic substances, such as gadolinium.

Using knowledge gained during “pre-processing” by our system in [23], extra-cranial tissues (air, bone, skin, fat, muscles, etc.) are first removed based on the segmentation created by a fuzzy c-means clustering algorithm [25, 26]. The remaining pixels (really voxels since they have thickness) form an intra-cranial mask. An expert system uses information from multi-spectral and local statistical analysis to first separate suspected tumor from the rest of the intra-cranial mask, then refine the segmentation into a final set of regions containing tumor. A rule-based expert system shell, CLIPS [27, 28], is used to organize the system. Low level modules for image processing and high level modules for image analysis are all written in C and called as actions from the right hand sides of the rules.

The system described in this paper provides a completely automatic (no human intervention on a per volume basis) segmentation and labeling of tumor after a rule set was built from a set of “training images”. For the purposes of tumor volume tracking, segmentations from contiguous slices (within the same volume) are merged to calculate total tumor size in 3D. The tumor segmentation matches well with radiologist-labeled “ground truth” images and is comparable to results generated by a supervised segmentation technique.

The remainder of the paper is divided into four sections. Section 2 discusses the slices processed and gives a brief overview of the system. Section 3 details the system’s the major processing stages and the knowledge used at each stage. The last two sections present the experimental results, an analysis of them, and future directions for this work.

2 Domain Background

2.1 Slices of Interest for the Study

The system described here can process any transaxial slice [29, 30] (intersecting the long axis of the human body) starting from an initial slice 7 to 8 cm from the top of the brain and upward. This range of slices provides a good starting point in tumor segmentation, due to the relatively good signal uniformity within the MR coil used [23]. Each brain slice consists of three feature images: T1-weighted (T1), proton density weighted (PD), and T2-weighted (T2) [3]¹.

An example of a normal slice after segmentation is shown in Figures 1(a) and (b). Figures 1(c) and (d) show an abnormal slice through the ventricles, though pathology may exist within any given slice. The labeled normal intra-cranial tissues of interest are: CSF (dark gray) and the parenchymal tissues, white matter (white) and gray matter (black). In the abnormal slice, pathology (light gray) occupies an area that would otherwise belong to normal tissues. In the approach described here, only part of the pathology (gadolinium-enhanced tumor) is identified and labeled.

A total of 120 slices containing radiologist diagnosed glioblastoma-multiforme tumor were available for processing. Table 1 lists the distribution of these slices across sixteen volumes of seven patients who received varying levels of treatment, including surgery, radiation therapy, and chemo-therapy prior to initial acquisition and between subsequent acquisitions. Using a criteria of tumor size (per slice) and level of gadolinium enhancement to capture the required characteristics of all data sets acquired with this protocol, a training

¹Each slice has a thickness of 5mm with no gap between consecutive slices, field of view of 240mm (pixel size 0.94 mm and image size 256x256 pixels), and T1-weighted:TR/TE of 600/11ms (spin echo), PD-weighted:TR/TE of 4000/17ms (fast spin echo), and T2-weighted:TR/TE of 4000/102ms (fast spin echo). All slices show gadolinium (Magnevist) enhancement, with a concentration of 0.1 mmol/kg and were acquired using in a 1.5 Tesla General Electric imaging coil. Signal uniformity was measured according to AAPM standards [31], with a cylindrical phantom with a diameter of 8 inches which was imaged with a field-of-view of 270 mm. To measure the worst-case non-uniformity, no smoothing was applied. Non-uniformity was measured for each transaxial plane, and resulted in values between 89% and 94% for all image sequences. No gradients in signal intensity were observed in the data sets, nor was any within slice non-uniformity. All imaging was performed post-contrast, avoiding any registration problems. The MR scanner provides 12-bit data which was used without further scaling.

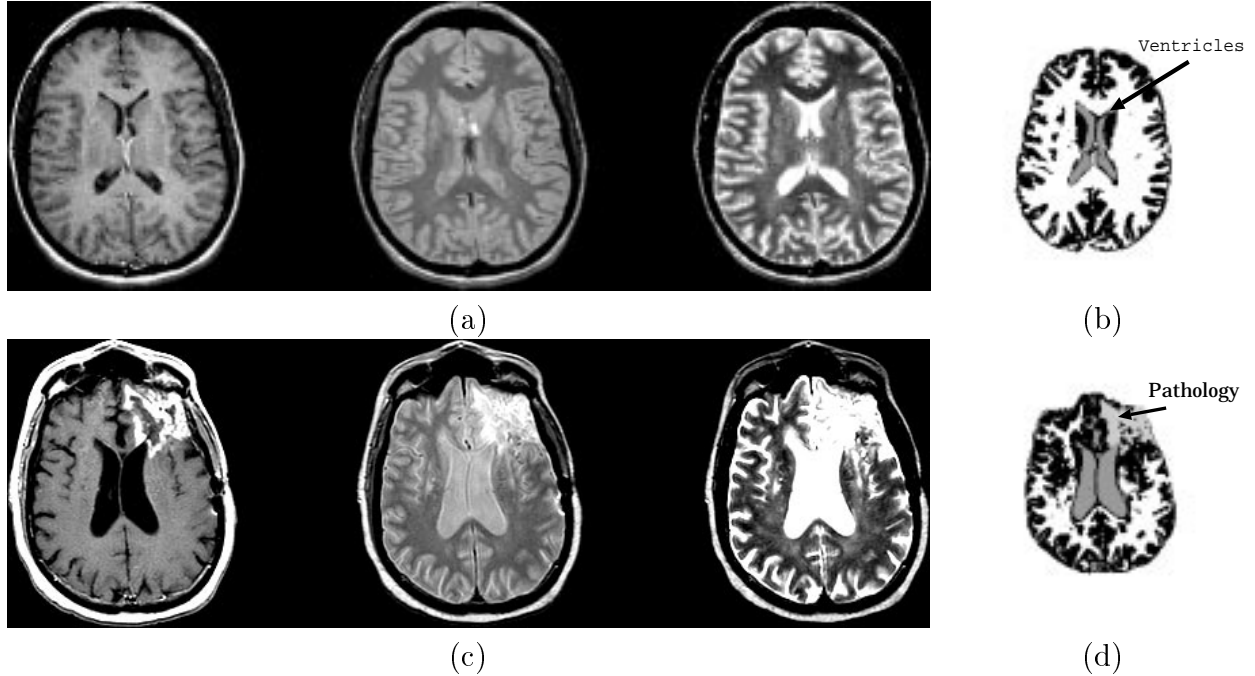

Figure 1: Slices of Interest: (a) raw data from a normal slice (T1-weighted, PD and T2-weighted images from left to right) (b) after segmentation (c) raw data from an abnormal slice (T1-weighted, PD and T2-weighted images from left to right) (d) after segmentation. White=white matter; Black=gray matter; Dark Gray=CSF; Light Gray=Pathology in (b) and (d).

subset of seventeen slices was created. The heuristics discussed in Section 3 were extracted from the training subset through the process of “knowledge engineering.” Knowledge engineering is not automated, but human directed. Heuristics are expressed in general terms, such as “higher end of the T1 spectrum” (which does not specify an actual T1 value). This provides knowledge that is more robust across slices, without regard to a slice’s particular thickness, scanning protocol, or signal intensity, as was the case in [23]. In contrast, multi-spectral efforts such as [32] tune imaging parameters, which may limit their application to slices with the same parameters. The generality of the system will be discussed in Section 5.

2.2 Knowledge-Based Systems

Knowledge is any chunk of information that effectively discriminates one class type from another [28]. In this case, tumor will have certain properties that other brain tissues will

Table 1: MR Slice Distribution. Parenthesis indicate the number of slices from that volume that were used as training.

	# Slices Extracted from Volume				
Pat	Baseline	Repeat 1	Repeat 2	Repeat 3	Repeat 4
2	8	9(9)	9	-	-
4	6	7	7(2)	-	-
5	6(6)	-	-	-	-
1	9	10	10	9	8
3	9	9	-	-	-
6	3	-	-	-	-
7	1	-	-	-	-

not and visa-versa. In the domain of MRI volumes, there are two primary sources of knowledge available. The first is pixel intensity in feature space, which describes tissue characteristics within the MR imaging system, which are summarized in Table 2 (based on a review of literature [33, 34, 35]). The second is image/anatomical space and includes expected shapes and placements of certain tissues within the MR image, such as the fact that CSF lies within the ventricles, as shown in Figure 1(a). Our previous efforts in [21, 22, 23] exploited both feature-domain and anatomical knowledge, using one source to verify decisions based on the other source. The nature of tumors limits the use of anatomical knowledge, since they can have any shape and occupy any area within the brain. As a result, knowledge contained in feature space must be extracted and utilized in a number of novel ways. As each processing stage is described in Section 3, the specific knowledge extracted and its application will be detailed.

2.3 System Overview

A strength of the knowledge-based (KB) systems in [21, 22, 23] has been their “coarse-to-fine” operation. Instead of attempting to achieve their task in one step, incremental refinement is applied with easily identifiable tissues located and labeled first. Removing labeled pixels from further consideration allows a “focus” to be placed on the remaining

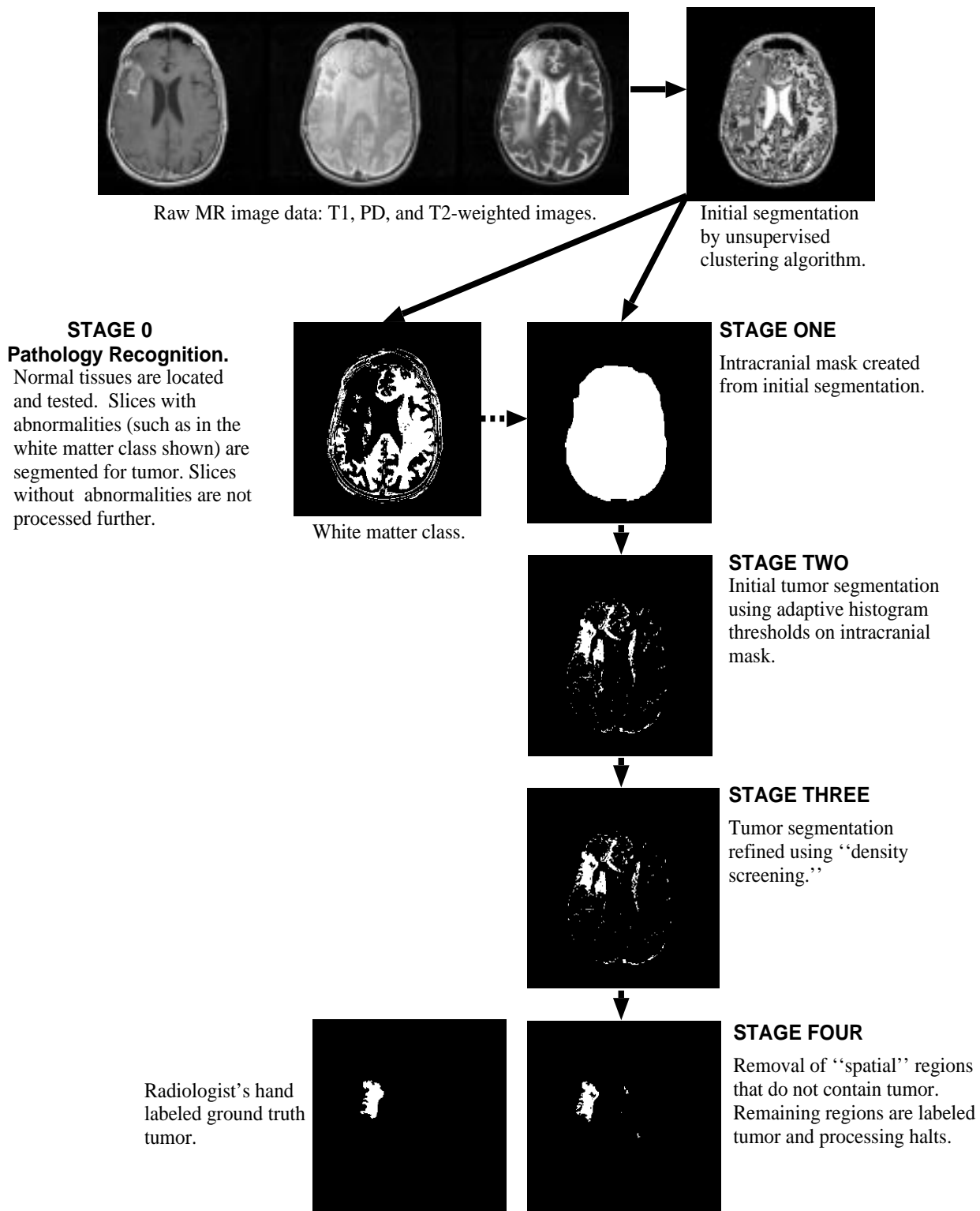

Figure 2: System Overview.

Table 2: A Synopsis of T1, PD, and T2 Effects on the Magnetic Resonance Image. TR=Repetition Time; TE=Echo Time.

Pulse Sequence (TR/TE)	Effect (Signal Intensity)	Tissues
T1-weighted (short/short)	Short T1 relaxation (bright)	Fat, Lipid-Containing Molecules, Proteinaceous Fluid, Paramagnetic Substances (Gadolinium)
	Long T1 relaxation (dark)	Neoplasm, Edema, CSF, Pure Fluid, Inflammation
PD-weighted (long/short)	High proton density (bright)	Fat, Fluids
	Low proton density (dark)	Calcium, Air, Fibrous Tissue, Cortical Bone
T2-weighted (long/long)	Short T2 relaxation (dark)	Iron containing substances (blood-breakdown products)
	Long T2 relaxation (bright)	Neoplasm, Edema, CSF, Pure Fluid, Inflammation

(fewer) pixels, where more subtle trends may become clearer. The tumor segmentation system is similarly designed. To better illustrate the system’s organization, we present it at a conceptual level. Figure 2 shows the primary steps in extracting tumor from raw MR data. Section 3 described these steps in more detail.

The system has five primary steps. First a pre-processing stage developed in previous works [21, 22, 23], called Stage Zero here, is used to detect deviations from expected properties within the slice. Slices that are free of abnormalities are not processed further. Otherwise, Stage One extracts the intra-cranial region from the rest of the MR image based on information provided by pre-processing. This creates an image mask of the brain that limits processing in Stage Two to only those pixels contained by the mask. In fact, a particular Stage operates only on the foreground pixels that are contained in a mask produced by the completion of the previous Stage.

An initial tumor segmentation is produced in Stage Two through a combination of adaptive histogram thresholds in the T1 and PD feature images. The initial tumor segmentation is passed on to Stage Three, where additional non-tumor pixels are removed via

a “density screening” operation. Density screening is based on the observation that pixels of normal tissues are grouped more closely together in feature space than tumor pixels.

Stage Four completes tumor segmentation by analyzing each spatially disjoint “region” in image space separately. Regions found to be free of tumor are removed, with those regions remaining labeled as tumor. The resulting image is considered the final tumor segmentation and can be compared with a ground truth image.

3 Classification Stages

3.1 Stage Zero: Pathology Detection

All slices processed by the tumor segmentation system have been automatically classified as abnormal. They are known to contain glioblastoma-multiforme tumor based on radiologist pathology reports. Since this work is an extension of previous work, knowledge generated during “pre-processing” is available to the tumor segmentation system. Detailed information can be found in [21, 22, 23], but a brief summary is provided.

Slice processing begins by using an unsupervised fuzzy c-means (FCM) clustering algorithm [25, 26] to segment the slice. The initial FCM segmentation is passed to an expert system which uses a combination of knowledge concerning cluster distribution in feature space and anatomical information to classify the slice as normal or abnormal. Two examples of knowledge (implemented as rules) used in the predecessor system are: (1) in a normal slice, CSF belongs to the cluster center with the highest T2 value in the intracranial region; (2) in image space, all normal tissues are roughly symmetrical along the vertical axis (defined by each tissue having approximately the same number of pixels in each brain hemisphere), while tumors often have poor symmetry. Abnormal slices are detected by their deviation from “expectations” concerning normal MR slices, such as the one shown in Figure 2 whose white matter class failed to completely enclose the ventricle area. An abnormal slice with the facts generated in labeling it abnormal are passed on to the tumor segmentation system. Normal slices have all pixels labeled.

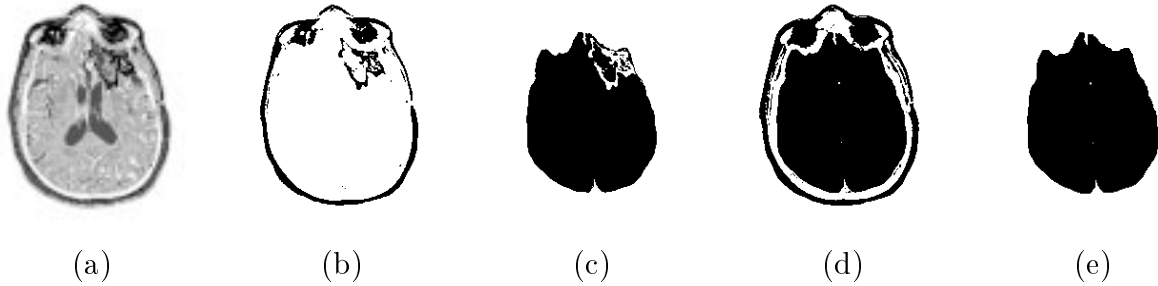

Figure 3: Building the Intra-Cranial Mask. (a) The original FCM-segmented image; (b) pathology captured in Group 1 clusters; (c) intra-cranial mask using only Group 2 clusters; (d) mask after including Group 1 clusters with tumor; (e) mask after extra-cranial regions are removed.

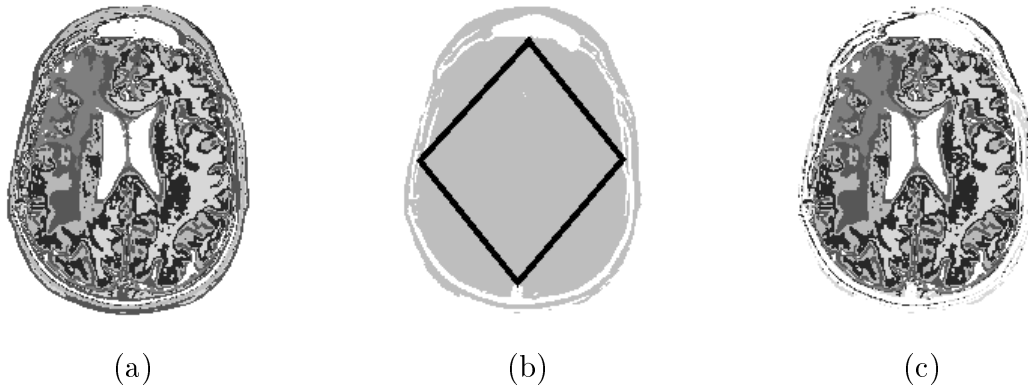

Figure 4: (a) Initial segmented image; (b) a quadrangle overlaid on (a); (c) classes that passed quadrangle test.

3.2 Stage One: Building the Intra-Cranial Mask

The first step in the system presented here is to isolate the intra-cranial region from the rest of the image. During pre-processing, extra and intra-cranial pixels were distinguished primarily by separating the clusters from the initial FCM segmentation into two groups: Group 2 for brain tissue clusters, and Group 1 for the remaining extra-cranial clusters. Occasionally, enhancing tumor pixels can be placed into one or more Group 1 clusters with high T1-weighted centroids. In most cases, these pixels can be reclaimed through a series of morphological operations (described below). As shown in Figures 3(b) and (c), however, the tumor loss may be too severe to recover morphologically without distorting the intra-cranial mask.

Group 1 clusters with significant “Lost Tumor” can be located, however. During pre-processing, Group 1 and 2 clusters were separated based on the observation that extra-cranial tissues surround the brain and are not found within the brain itself. A “quadrangle” was developed by Li in [21, 36] to roughly approximate the intra-cranial region. Group 1 and 2 clusters were then discriminated by counting the number of pixels a cluster had within the quadrangle. Clusters consisting of extra-cranial tissues will have very few pixels inside this estimated brain, while clusters of intra-cranial tissues will have a significant number. An example is shown in Figure 4.

A Group 1 cluster is considered to have “Lost Tumor” here if more than 1% of its pixels were contained in the approximated intra-cranial region. The value of 1% is used to maximize the recovery of lost tumor pixels because extra-cranial clusters with no lost tumor will have very few pixels within the quadrangle, if any at all. Pixels belonging to Lost Tumor clusters (Figure 3(b)) are merged with pixels from all Group 2 clusters (Figure 3(c)) and set to foreground (a non-zero value), with all other pixels in the image set to background (value=0). This produces a new intra-cranial mask similar to the one shown in Figure 3(d).

Since a Lost Tumor cluster is primarily extra-cranial, its inclusion in the intra-cranial mask introduces areas of extra-cranial tissues, such as the eyes and skin/fat/muscle. To remove these unwanted extra-cranial regions (and recover smaller areas of lost tumor, mentioned above), a series of morphological operations [37] are applied, which use window sizes that are the smallest possible (to minimize mask distortion) while still producing the desired result.

Small regions of extra-cranial pixels are removed and separation of the brain from meningeal tissues is enhanced by applying a 5×5 closing operation to the background. Then the brain is extracted by applying an eight-wise connected components operation [37] and keeping only the largest foreground component (the intra-cranial mask). Finally, “gaps” along the periphery of the intra-cranial mask are filled by first applying a 15×15 closing,

then a 3×3 erosion operation. An example of the final intra-cranial mask can be seen in Figure 3(e).

3.3 Stage Two: Multi-spectral Histogram Thresholding

Given an intra-cranial mask from Stage One, there are three primary tissue types: pathology (which can include gadolinium-enhanced tumor, edema, and necrosis), the brain parenchyma (white and gray matter), and CSF. We would like to remove as many pixels belonging to normal tissues as possible from the mask.

Each MR voxel of interest has a $\langle T1, PD, T2 \rangle$ location in \mathfrak{R}^3 , forming a feature-space distribution. Based on the knowledge in Table 2, and the fact that pixels belonging to the same tissue type will exhibit similar relaxation behaviors (T1 and T2) and water content (PD), they will then also have approximately the same location in feature space [38]. Figure 5(a) shows the signal-intensity images of a typical slice, while (b) and (c) show histogram for the bivariate features T1/PD and T2/PD, respectively, with approximate tissue labels overlaid. There is some overlap between classes because the graphs are projections and also due to “partial-averaging” where different tissue types are quantized into the same voxel.

The typical relationships between enhancing tumor and other brain tissues can also be seen in Figure 6, which are histograms for each of the three feature images. These distributions were examined and interviews were conducted with experts concerning the general makeup of tumorous tissue, and the behavior of gadolinium enhancement in the three MRI protocols. From these sources, a set of heuristics were extracted that could be included in the system’s knowledge base:

1. Gadolinium-enhanced tumor pixels occupy the higher end of the T1 spectrum.
2. Gadolinium-enhanced tumor pixels occupy the higher end of the PD spectrum, though not with the degree of separation found in T1 space [39].



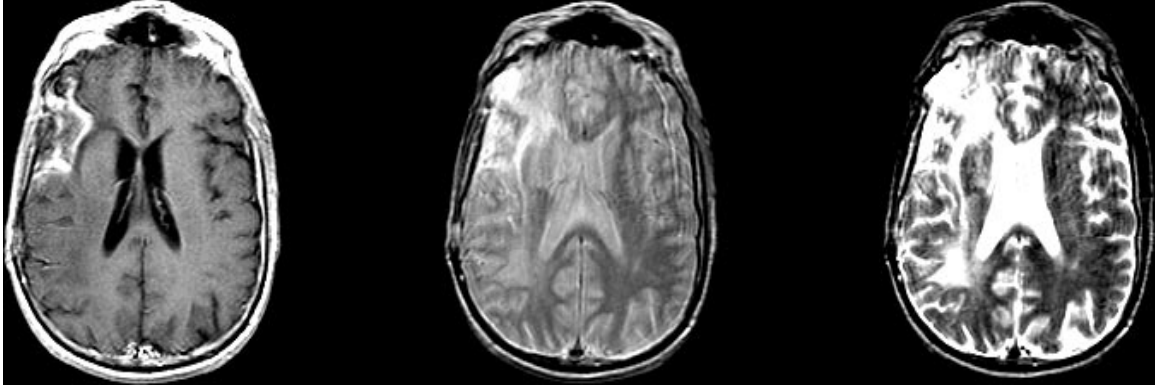

(a)



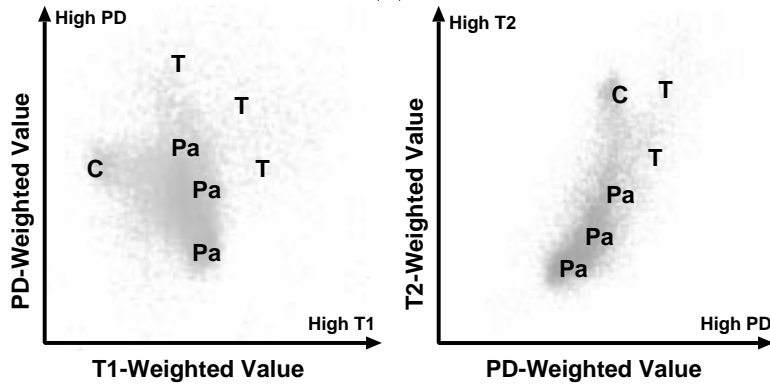

(b)

(c)

Figure 5: (a) Raw T1, PD, and T2-weighted Data. The distribution of intra-cranial pixels are shown in (b) T1-PD and (c) PD-T2 feature space. C = CSF, Pa = Parenchymal Tissues, T = Tumor

3. Gadolinium-enhanced tumor pixels were generally found in the “middle” of the T2 spectrum, making segmentation based on T2 values difficult.
4. Slices with greater enhancement had better separation between tumor and non-tumor pixels, while less enhancement resulted in more overlap between tissue types.

Analysis of these heuristics revealed that histogram thresholding could provide a simple, yet effective, mechanism for gross separation of tumor from non-tumor pixels (and thereby an implementation for the heuristics). In fact, in the T1 and PD spectrums, the signal intensity having the greatest number of pixels, that is, the histogram “peaks,” were found to be effective thresholds that work across slices, even those with varying degrees of



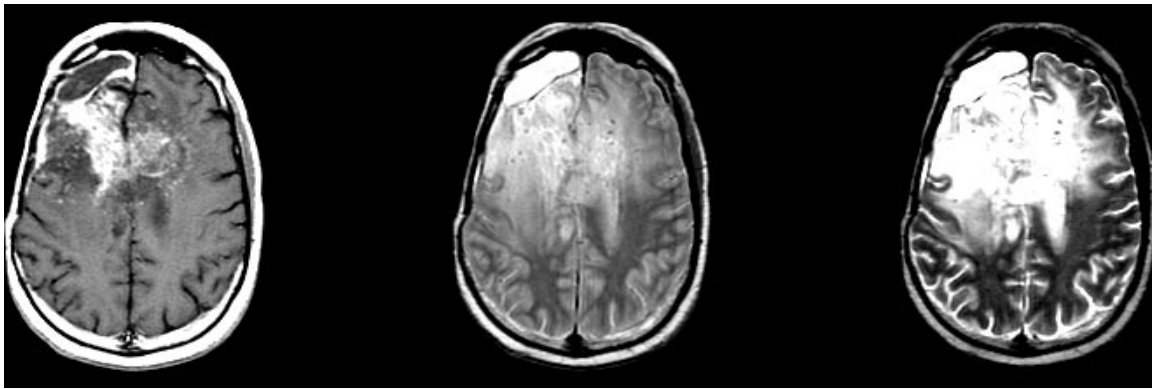

(a) Raw Data



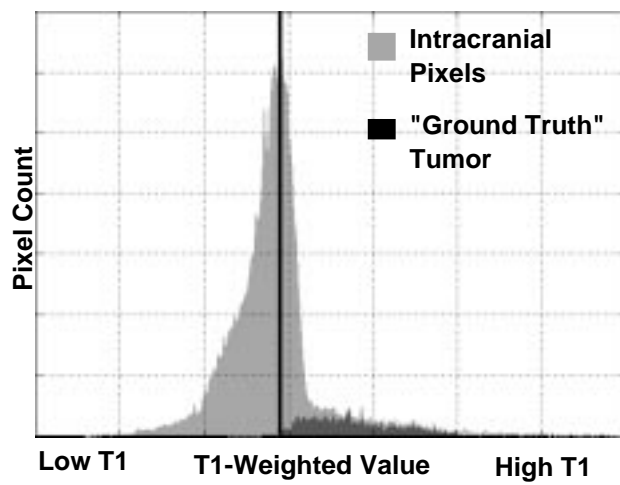

(b) T1-weighted Histogram



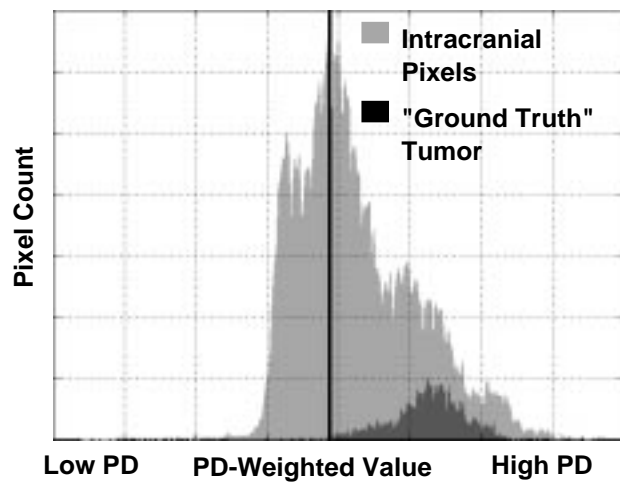

(c) PD-weighted Histogram



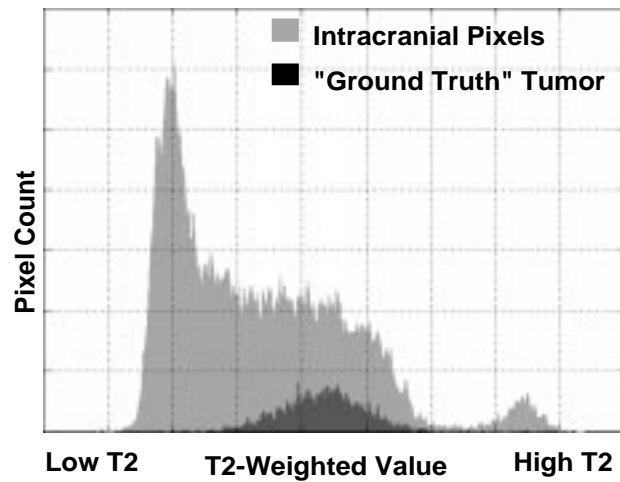

(d) T2-Weighted Histogram

Figure 6: Histograms for Tumor and the Intra-Cranial Region. Solid black lines indicates thresholds in T1 and PD-weighted space.

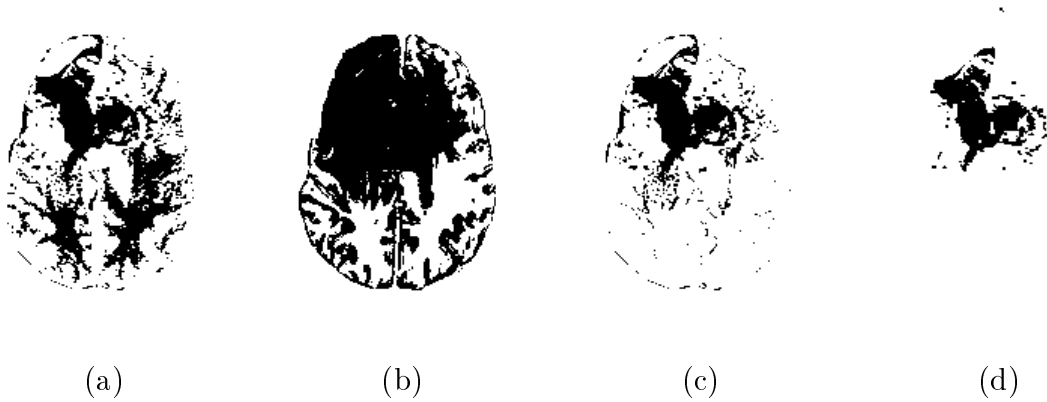

Figure 7: Multi-spectral Histogram Thresholding of Figure 6. (a) T1-weighted thresholding; (b) PD-weighted thresholding; (c) Intersection of (a) and (b); (d) Ground truth.

gadolinium enhancement. An example of this is shown in Figure 6. The T2 image had no such property that was consistent across all training slices and was excluded.

For a pixel to survive thresholding, its signal intensity value in a particular feature had to be greater than the intensity threshold for that feature. Figures 7(a) and (b) show the results of applying the T1 and PD histogram “peak” thresholds in Figures 6(b) and (c). In both of these thresholded images a significant number of non-tumor pixels have been removed, but some non-tumor pixels remain in each thresholded image. Since the heuristics listed above state that gadolinium enhanced tumor has a high signal intensity in both the T1 and PD features, additional non-tumor pixels can be removed by intersecting the two images (where a pixel remains only if it’s present in both images). An example is shown in Figure 7(c).

3.4 Stage Three: “Density Screening” in Feature Space

The thresholding process in Stage Two provides a good initial tumor segmentation, such as the one shown in Figure 7(c). Comparing it with the ground truth image Figure 7(d), a number of pixels in the initial tumor segmentation are not found in the ground truth image and should be removed. Additional thresholding is difficult to perform, however, without possibly removing tumor as well as non-tumor pixels.

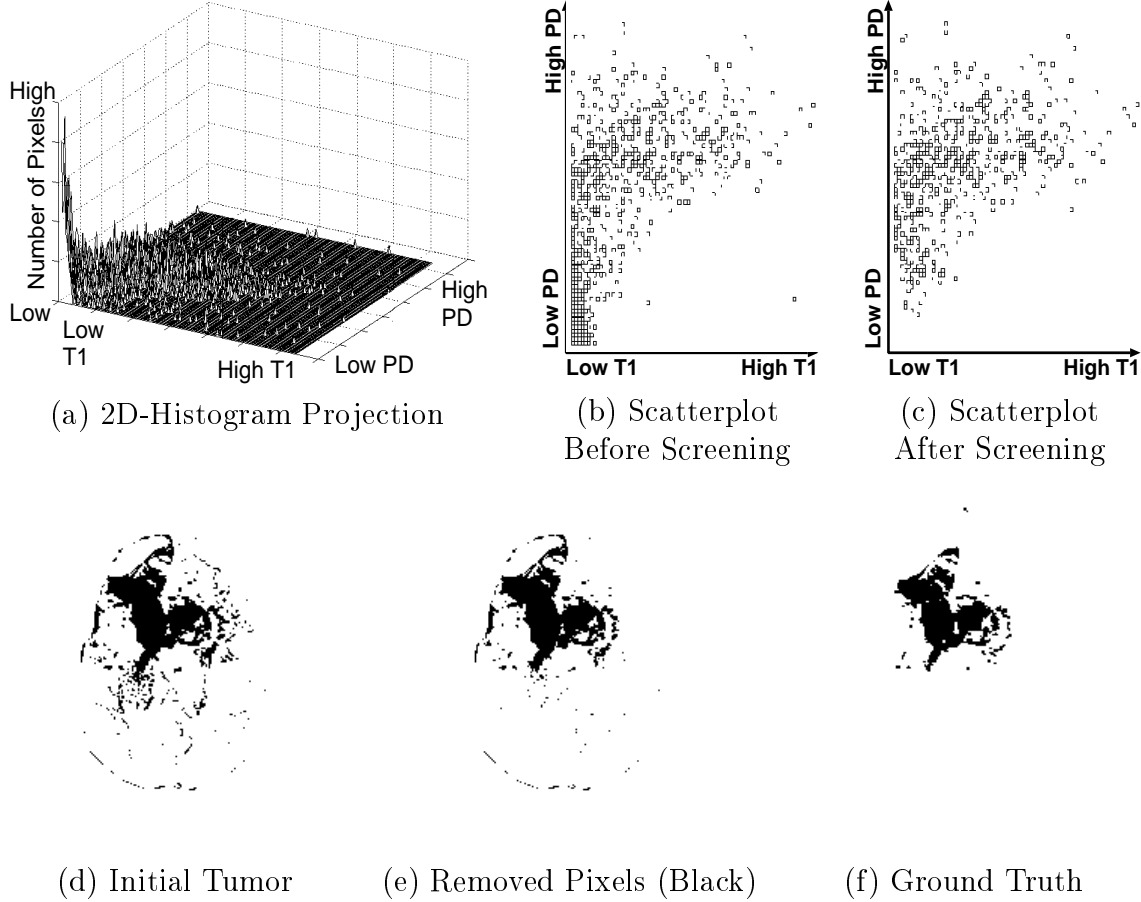

Figure 8: Density Screening Initial Tumor Segmentation From Figure 7(c).

Pixels belonging to the same tissue type will have similar signal intensities in the three feature spectrums. Because normal tissue types have a more or less uniform cellular makeup [33, 34, 35], their distribution in feature space will be relatively concentrated [38]. In contrast, tumor can have significant variance, depending on the local degrees of enhancement and tissue inhomogeneity within the tumor due to the presence of edema, necrosis, and possibly some parenchymal cells captured by the partial-volume effect. Figures 5 (b) and (c) show the different spreads in feature space for normal and tumor pixels. Pixels belonging to parenchymal tissues and CSF are grouped more densely by intensity, while pixels belonging to tumor are more widely distributed.

By exploiting this “density” property, non-tumor pixels can be removed without affecting the presence of tumor pixels. Called “density screening,” the process begins by creating

a 3-dimensional histogram for all pixels remaining in the initial tumor segmentation image after thresholding. The histogram array itself has a $T1_range \times PD_range \times T2_range$ size of $128 \times 128 \times 128$ intensity bins. For each feature, the maximum and minimum signal intensity values in the initial tumor segmentation are found and quantized into the histogram array (i.e., the minimum T1 intensity value occupies T1 Bin 1, the maximum T1 intensity value occupies T1 Bin 128), with all T1 values in between “quantized” into one of the 128 bins. This quantization was done for two reasons. First, sizes of a three-dimensional histogram quickly became prohibitively large to store and manipulate. Even a 256^3 histogram has nearly 17 million elements. Secondly, levels of quantization can make the “dense” nature of normal pixels more apparent while still leaving tumor pixels relatively spread out. For the 12-bit data studied here, after thresholding, slices had a range of approximately 800 intensity values in each feature. The actual value of 128 was empirically selected. Using 64 bins blurred the separation of tumor and non-tumor pixels in training slices where the tumor boundary was not as well defined. Values similar to 128, such as 120 or 140, are unlikely to significantly change the “quantization” effect and should yield similar results. The histograms and scatterplots shown in Figure 8 were created using 128 bins.

From the 3D histogram, three 2D projections are generated: T1/PD, T1/T2, and PD/T2. An example 2D projection is shown in Figure 8(a), which was generated from the slice shown in Figure 7(c). A corresponding scatterplot is shown in Figure 8(b). The bins with the most pixels (the highest “peaks” in Figure 8(a)) can be seen in the lowest T1/PD corner and are comprised of non-tumorous pixels that should be removed. In contrast, tumor pixels, while greater in number, are more widespread and have lower peaks in their bins.

In each projection, the highest peak is found and designated as the starting point for a region growing [40] process that will “clear” any neighboring bin whose cardinality (number of pixels in that bin) is greater than a set threshold (T1/PD=3, T1/T2=4, PD/T2=3).

This will result in a new scatterplot similar to that shown in Figure 8(c). A pixel is removed from the tumor segmentation if it corresponds to a bin that has been “cleared” in any of the three feature-domain projections. Figures 8(d) and (e) are the tumor segmentation before and after the entire density screening process is completed. Note that the resulting image is closer to ground truth.

The thresholds used were determined from training slices by creating a 3D histogram, including 2D projections, using only pixels contained in the initial tumor segmentation. Then the ground truth tumor pixels for each slice were overlaid on the respective projections. So, given a 3D histogram of an initial tumor segmentation, all pixels not in the ground truth image are removed, leaving only tumor behind without changing the dimensions and quantization levels of the histogram. The respective 2D projections of all training slices were examined. It was found that the smallest bin cardinality bordering a bin occupied by known non-tumor pixels made an accurate threshold for the given projection. It should be noted, however, that the thresholds were based on the 256×256 images used in this research and would need to be scaled to accommodate images of different sizes, such as 512×512 .

3.5 Stage Four: Region Analysis and Labeling

In Stages Two and Three, the knowledge extracted up to this point was applied to pixels individually. Stage Four, allows spatial information to be introduced by considering pixels on a region or component level.

Applying an eight-wise connected components operation [37] to the refined tumor segmentation generated by Stage Three, allows each region to be tested separately for the presence of tumor. An example is shown in Figure 9. After processing the intra-cranial mask shown in Figure 9(a) in Stages Two and Three, a refined tumor segmentation (b) is produced. The segmentation shows a number of spatially disjoint areas, but ground



Figure 9: Regions in Image Space. After processing the intra-cranial mask (a), (b) is an initial tumor segmentation. Only one region, as shown in the ground-truth image (c) is actual tumor. Region analysis discriminates between tumorous and non-tumorous regions.

truth tumor in Figure 9(c) shows that only one region actually contains tumor. Therefore, decisions must be made regarding which regions contain tumor and which do not.

3.5.1 Removing Meningial Regions

In addition to tumor, meningial tissues immediately surrounding the brain, such as the dura or pia mater, receive gadolinium infused blood. As a result they can have a high T1 signal intensity that may interfere with the knowledge base’s assumption in Section 3.5.2 that regions with the highest T1 value are most likely tumor. These extra-cranial tissues can be identified and removed via anatomical knowledge by noting that since they are thin membranes, meningial regions should lie along the periphery of the brain in a relatively narrow margin.

Figure 10 shows that an approximation of the brain periphery can be used to detect meningial tissues. The unusual shape of the intra-cranial region is due to prior resection surgery. The periphery is created by applying a 7×7 erosion operation to the intra-cranial mask and subtracting the resultant image from the original mask, as shown in Figure 10(a-c). Each component or separate region in the refined tumor mask is now intersected with the brain periphery. Any region which has more than 50% of its pixels contained in the periphery is marked as meningial tissue and removed. Figure 10(d) shows a tumor segmentation which is intersected with the periphery from Figure 10(c). In Figure 10(e),

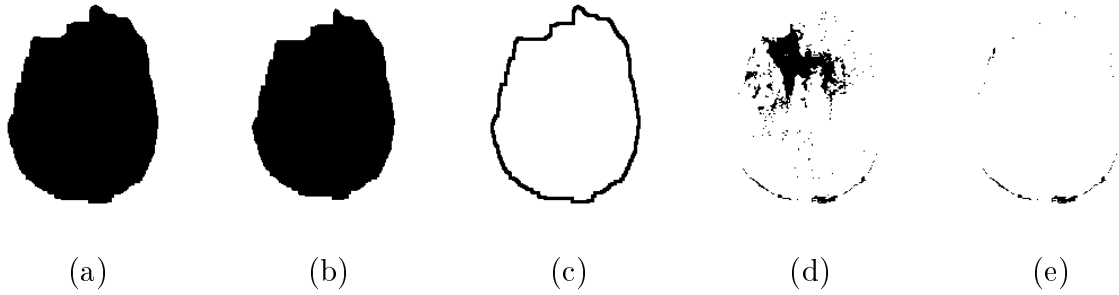

Figure 10: Removing Meningial Pixels. A “ring” that approximates the brain periphery is created by applying a 7×7 erosion operation to the intra-cranial mask (a), resulting in image (b). Subtracting (b) from (a), creates a “ring”, shown in (c). By overlaying this “ring” onto a tumor segmentation (d), small regions of meningeal tissues (e) can be detected and removed. The unusual shape of the intra-cranial region is due to prior resection surgery.

the pixels that will be removed by this operation are shown and they are indeed meningeal pixels.

3.5.2 Removing Non-Tumor Regions

Once any extra-cranial regions have been removed, the knowledge base is applied to discriminate between regions with and without tumor based on statistical information about the region. A region mean, standard deviation, and skewness in $\langle T1 \rangle$, $\langle PD \rangle$, and $\langle T2 \rangle$ feature space respectively are used as features. The concept exploited is that trends and characteristics described at a pixel level in Table 2 and Section 3.3 are also applicable on a region level. By sorting regions in feature space based upon their mean values, rules based on their relative order can be created:

1. Large regions that contain tumor will likely contain a significant number of pixels that are of highest intensity in T1 and PD space, while regions without tumor likely contain a significant number of pixels of lowest intensity in T1 and PD space.
2. The means of regions with similar tissue types neighbor one another in feature space.
3. The intra-cranial region with the highest mean T1 value and a “high” PD and T2 value, is considered “First Tumor,” against which all other regions are compared.

Figure 11: Using Pixel Counts to Remove Non-Tumorous Regions. Given a refined tumor segmentation after Stage Three (a), spatial regions with a significant number of pixels highest in T1 space (b) or PD space (c) are likely to contain tumor. Regions with pixels lowest in T1 space (d) are unlikely to contain significant tumor. Ground truth is shown in (e).

4. Other regions that contain tumor are likely to fall within 1 to 1.5 standard deviations (depending on region size) of First Tumor in T1 and PD space.

While most glioblastoma-multiforme tumor cases have only one tumorous spatially compact region that has the highest mean T1 value, in some cases, the tumor has grown such that it has branched into both hemispheres of the brain, causing the tumor to appear disjoint in some slices, or it has fragmented as a result of treatment. Also, different tumor regions do not enhance equally. Thus, cases can range from a single well-enhancing tumor to a fragmented tumor with different levels of enhancement. In comparison, the makeup of non-tumor regions is generally more consistent than in tumorous regions. Therefore, the knowledge base is designed to facilitate removal of non-tumor regions because their composition can be more reliably modeled and detected.

Regions that comply with the first heuristic listed above are the easiest to locate and their statistics can be used to examine the remaining regions. To apply the first heuristic, three new image masks are created. The first image mask takes the refined tumor segmentation image and keeps only 20% of the highest T1 value pixels (i.e., if there were 100 pixels in the refined tumor image, the 20 pixels with the highest T1 values are kept). The second mask keeps the highest 20% in PD space, while the third mask keeps the 30% lowest in T1 space. Each region is isolated and intersected with each of the 3 masks created. The

Table 3: Region Labeling Rules Based on Pixel Presence.

Region Size	Pixels in intersections with the 3 masks	Action
≤ 5	Any Bottom T1 Pixels AND Less than 2 Top T1 Pixels	Remove Non-Tumor
≥ 500	More than $RegionSize \times 0.06$ Top T1 Pixels	Label As Tumor
≥ 5	No Top T1 Pixels AND More Than $RegionSize \times 0.005$ Bottom T1 Pixels AND Less Than $RegionSize \times 0.01$ Top PD Pixels	Remove

number of pixels of the region in a particular mask is recorded and compared with the rules listed in Table 3. An example is shown in Figure 11.

Regions that do not activate any of the rules in Table 3 remain unlabeled and are analyzed using the last two heuristics.

According to the third heuristic, given a region that has been positively labeled tumor as a point of reference, a search can be made in feature space for neighboring tumor regions. Normally, the region with the highest T1 mean value can be selected as this point of reference (called “First Tumor”). To guard against the possibility that an extra-cranial region (usually meningeal tissues at the inter-hemispheric fissure) has been selected instead, the selected region is verified via the heuristic that a tumor region will not only have a very high T1 mean value, but will also occupy the highest half of all regions in sorted PD and T2 mean space. For example, if there were 10 regions total, the region being tested must be one of the 5 highest mean values in both PD and T2 space. If the candidate region passes, it is confirmed as First Tumor. Otherwise, it is discarded and the region with the next highest T1 mean value is selected for testing as First Tumor.

Once First Tumor has been confirmed, the search for neighboring tumor regions can begin. Although tumorous regions can have between-slice variance, the third and fourth heuristics hold for the purpose of separating tumor from non-tumor regions within a given slice. Furthermore, the standard deviations in T1 and PD space of a known tumor region were found to be a useful and flexible distance measure.

Table 4: Region Labeling Rules Based on Statistical Measurements. *Largest* is the largest known tumor region.

(a) Rules Based on Standard Deviation (SD) of “First Tumor”

Region Size	If Region’s Mean Values are:	Action
≤ 10 OR $\geq Largest/4$	More than 1 SD away in T1 space OR More than 1 SD away in PD space.	Remove
≥ 10 AND $\leq Largest/4$	More than 1.5 SD away in T1 space AND More than 1.5 SD away in PD space.	Remove

(b) Labeling Rules Based on Region Statistics

≥ 100	Region <i>T1_Skewness</i> ≤ 0.75 AND Region <i>PD_Skewness</i> ≤ 0.75 AND Region <i>T2_Skewness</i> ≤ 0.75	Remove
------------	---	--------

Table 4(a) lists the two rules that used the standard deviation to remove non-tumor regions, based on the size (number of pixels) of the region being tested. The rule in Table 4(b) serves as a tie-breaker for some regions that were not labeled before. The term *Largest* is used to indicate the largest known tumor region. In most cases there was only a single tumor region, so the “first tumor” region was also the *Largest* region. In cases where tumor was fragmented, however, a larger tumorous region will provide a more robust mean and standard deviation for the distance measure. Therefore, the system would find *Largest* by searching for the largest region that was within one standard deviation in both T1 and PD space to the First Tumor region.

After the rules in Table 4 are applied, all regions that were not removed are labeled as tumor, and the segmentation process terminates.

4 Results

4.1 Knowledge-Based Vs. Ground Truth

A total of 120 slices, including the 17 training slices described in Section 2.1, were within the slice range of the system and known to contain tumor. After processing by the system, the slices were compared with “ground-truth” tumor segmentations that were created by radiologist hand labeling [41]. Error was found between the two segmentations, both false

Table 5: Comparison of Knowledge-Based Tumor Segmentation Vs. Hand Labeled Segmentation Per Volume.

Patient	Scan	True Positive	False Positive	False Negative	Tumor Size	Percent Match	Corr. Ratio	“True” False Positive
1	Base	6921	2700	234	7155	0.97	0.78	80
1	R1	7038	3879	196	7234	0.97	0.70	467
1	R2	7285	4869	176	7461	0.98	0.65	496
1	R3	6206	3261	166	6372	0.97	0.72	227
1	R4	5930	3130	48	5978	0.99	0.63	47
2	Base	7892	5976	408	8300	0.95	0.54	18
2	R1	10092	3481	1059	11151	0.91	0.75	66
2	R2	14822	4961	1012	15834	0.94	0.78	219
3	Base	8917	1635	581	9498	0.94	0.85	47
3	R1	5003	2619	169	5172	0.97	0.71	89
4	Base	3054	1536	75	3129	0.98	0.73	124
4	R1	3627	2082	659	4286	0.85	0.43	1092
4	R2	2506	1020	1103	3609	0.69	0.46	495
5	Base	829	573	173	1002	0.83	0.54	161
6	Base	1425	624	0	1425	0.96	0.78	53
7	Base	177	175	0	177	1.00	0.51	54

positives (where the system indicated tumorous pixels where ground truth did not) and false negatives (where ground truth indicated tumorous pixels that the system did not).

To compare how well (on a pixel level) the KB method corresponded with ground truth, two measures were used. The first, “percent match,” is simply the number of true positives divided by the total tumor size. The second, is called a “correspondence ratio,” and was created to account for the presence of false positives:

$$\text{Correspondence Ratio} = \frac{\text{True Pos.} - (0.5 * \text{False Pos.})}{\text{Number Pixels in Ground Truth Tumor}}$$

For comparing on a per volume basis, the average value for Percent Match was generated using:

$$\text{Average \% Match} = \frac{\sum_{i=1}^{\text{slices in set}} (\% \text{ match})_i \times (\text{number ground truth pixels})_i}{\sum_{i=1}^{\text{slices in set}} (\text{number ground truth pixels})_i}$$

The average value for the Correspondence Ratio is similarly generated.

Table 5 lists the results of the KB system on a per-volume basis. The results show that the KB system performs well overall. We note that 89 of the 120 slices had a Percent Match rating of 90% or higher. Slices that showed significant False Negative presence were primarily the result of two situations. Some tumor could be lost during the intra-cranial extraction stage. One test slice (from Patient 4 Repeat Scan 2) had significant tumor pixels lost during the morphological operations following tumor recovery from the quadrangle test. In four uppermost test slices (all from Patient 1), part of the tumor had grown beyond the intra-cranial region into an area normally occupied by surrounding meningeal membranes, which have an increased percentage presence in the uppermost slices. The tumor’s location within these membranes, combined with the reduced brain size complicated extraction. Other instances of tumor loss occurred when the system captured the tumor borders, but not its interior, possibly due to more subtle gadolinium enhancement (still detected by the radiologist, but not clear enough in feature space) [42], or cases where necrosis prevented circulation of the enhancing agent, but the radiologist made a conservative diagnosis and marked the area as tumor.

Overall, the KB approach tended to significantly overestimate the tumor volume. Only one volume in Table 5 shows underestimation (Patient 4 Repeat Scan 2), and that can be traced to one test slice with significant tumor underestimation (described above). The tendency to over-estimate is consistent with the system’s paradigm, since only those pixels positively believed to be non-tumor are removed, defaulting areas of uncertainty to be labeled as tumor.

To show the nature of the false positives in the knowledge-based system, an additional measurement, “true” false positives, were added to Table 5 to indicate how many of the false positives were actually not connected spatially to any ground truth tumor. This number is less than 15% of the false positives with 2 exceptions. An examination of the process of creating ground-truth images revealed a 5% inter-observer variability in tumor volume [41]. We also note that all brain tumors have micro-infiltration beyond the borders

Table 6: Comparison of kNN (k=7) Tumor Segmentation Vs. Hand Labeled Segmentation Per Volume.

Patient	Scan	True Positive	False Negative	False Positive	Percent Match	Corr. Ratio
1	Base	6430	782	3592	0.89	0.64
1	R1	6548	781	5410	0.89	0.52
1	R2	6544	925	5032	0.88	0.54
1	R3	5643	751	5227	0.88	0.47
1	R4	5274	935	5500	0.85	0.41
2	Base	6227	2167	3287	0.74	0.55
2	R1	5933	5217	6840	0.53	0.23
2	R2	7905	8199	7498	0.49	0.26
3	Base	6972	2570	4027	0.73	0.52
3	R1	3695	1476	2903	0.71	0.43
4	Base	2191	938	1716	0.70	0.43
4	R1	2105	2193	3432	0.49	0.09
4	R2	1988	1614	2869	0.55	0.15
5	Base	874	144	1490	0.86	0.13
6	Base	319	116	1085	0.22	-0.16
7	Base	175	1	1128	0.99	-2.21

defined with gadolinium enhancement. This is especially true in glioblastoma-multiformes, which are the most aggressive grade of primary glioma brain tumors, and no one can tell the exact tumor borders without invasive histopathological methods [24, 42, 43] and these were unavailable. As a result, ground truth images mark the areas of tumor exhibiting the most angiogenesis (formation of blood vessels, resulting in the greatest gadolinium concentration). Therefore, the knowledge-based system may capture tumor boundaries that extend into areas showing lower degrees of angiogenesis (which would still be treated during therapy) [43].

4.2 Knowledge-Based Vs. kNN

One of the advantages of this KB approach is that human based training regions of interest (ROI's), currently required for supervised techniques [44], are not necessary after rule acquisition. Yet, results can be as good, if not better, than those obtained from supervised methods, without the need to for time-consuming ROI selection, which make such methods

impractical for clinical use and do not guarantee satisfactory performance. Table 6 shows how well the supervised k-nearest neighbors (kNN) algorithm (k=7) [45] performed on the same slices processed by the KB system. The kNN method finds the k=7 labeled pixels from the ROI's closest to a test pixel and classifies the test pixel into the majority class of the associated ROI's. The kNN algorithm has been shown to be less sensitive to ROI selection than seed-growing, a commercially available supervised approach (ISG Technologies, Toronto, Canada) [44, 46].

It must be noted that the kNN results include extra-cranial pixels in the tumor class because kNN is applied to the whole image. No extraction of the actual tumor is done, which would require additional supervisor intervention. The kNN numbers shown here were the mean results over multiple trials of ROI selection, meaning that all kNN slice segmentations were effectively training slices. Furthermore, kNN introduces the question of inter and intra-observer variability, which was rated at approximately 9% and 5% respectively [47]. In contrast, the KB system was built from a small subset of the available slices and processed 103 slices in unsupervised mode with a static rule set allowing for complete repeatability.

4.3 Evaluation Over Repeat Scans

Examining tumor growth/shrinkage over multiple acquisitions, the total tumor volume for ground truth, the KB method, and kNN are compared in Table 7 and Figure 12. The kNN volumes shown are means over one or more trials and include the total inter and intra-observer standard deviation. The KB system is closer to the ground truth volume in 8 of the 16 cases, though the difference between the KB and kNN methods was less than the kNN standard deviation in 7 of the cases. More importantly, comparing their respective performances in Tables 5 and 6, the KB method has a smaller number of false negatives than the kNN method in all volumes compared, suggesting the KB method more closely matched ground truth than kNN.

Table 7: Tumor Volume Comparison (Pat. = Patient, GT = Ground Truth Volume, KB = Knowledge Based, kNN SD = kNN Standard Deviation, kNN Trial = Number of Trials, kNN Obs. = Number of kNN Observers.)

Pat.	Scan	GT Volume	KB Volume	kNN Volume	kNN SD	kNN Trials	kNN Obs.
1	Base	7155	9621	10022	732	5	2
1	R1	7234	10917	11958	2236	5	2
1	R2	7461	12154	11576	1615	5	2
1	R3	6372	9467	10870	4395	5	2
1	R4	5978	9060	10774	891	5	2
2	Base	8300	13868	9514	1635	5	2
2	R1	11151	13573	12773	2375	5	2
2	R2	15834	19783	15403	1942	5	2
3	Base	9498	10552	10999	1323	5	3
3	R1	5172	7622	6598	1830	5	3
4	Base	3129	4590	3907	643	4	2
4	R1	4286	5709	5537	592	4	2
4	R2	3609	3526	4857	727	4	2
5	Base	1002	1042	2364	N/A	1	1
6	Base	1425	2049	1404	N/A	1	1
7	Base	177	352	1303	207	4	2

Both methods showed an instance where the ground truth volume grew, yet they reported tumor shrinkage. The kNN method failed to correctly predict tumor growth in Patient 1, from Repeat Scan 1 to 2. Since the kNN volumes are based on multiple trials, it is difficult to assign a specific cause. The KB method failed to predict tumor growth in Patient 2, from the Baseline scan to Repeat Scan 1. According to pathology reports, the Baseline scan contained a significant amount of fluid, possibly hemorrhage, which artificially brightened regions surrounding the tumor in the PD scan and made the border between non-tumor and tumor pixels unusually diffuse. This distorted the histogram from which the initial tumor segmentation was based, resulting in significant overestimation of tumor volume. In Repeat Scan 1, however, not only had the fluid disappeared, but pathology reports noted a slight decrease in gadolinium enhancement. Thus, the initial

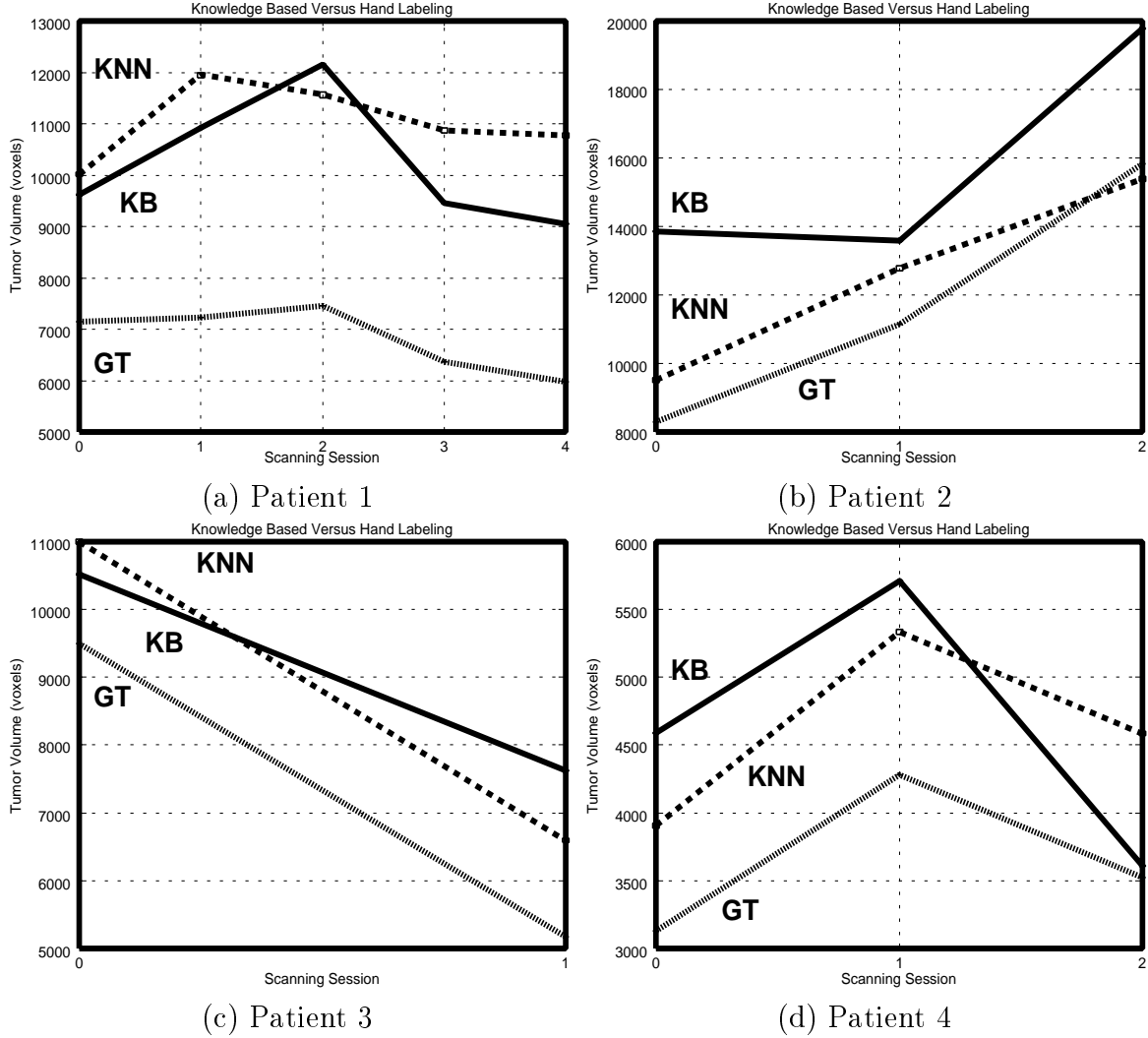

Figure 12: Tracking Tumor Growth/Shrinkage Over Repeat Scans. KB=Knowledge-Based System. kNN=k-Nearest Neighbors. GT=Ground Truth.

overestimation followed by the decreased gadolinium enhancement caused the trend to appear to be tumor shrinkage instead of growth. Patient 2 had received significant treatment (surgery and radiation therapy) prior to scanning, making the tumor boundaries particularly difficult to detect. In fact, a review of the pathology reports showed that radiologist estimations of the tumor volume had to be revised.

Finally, Figure 13 shows examples of the KB system's correspondence to hand-labeled tumor in slices. Figures 13(a-c) show a worst case segmentation, while (d-f) and (g-i) show an average and best case segmentation respectively. All three examples are from the test

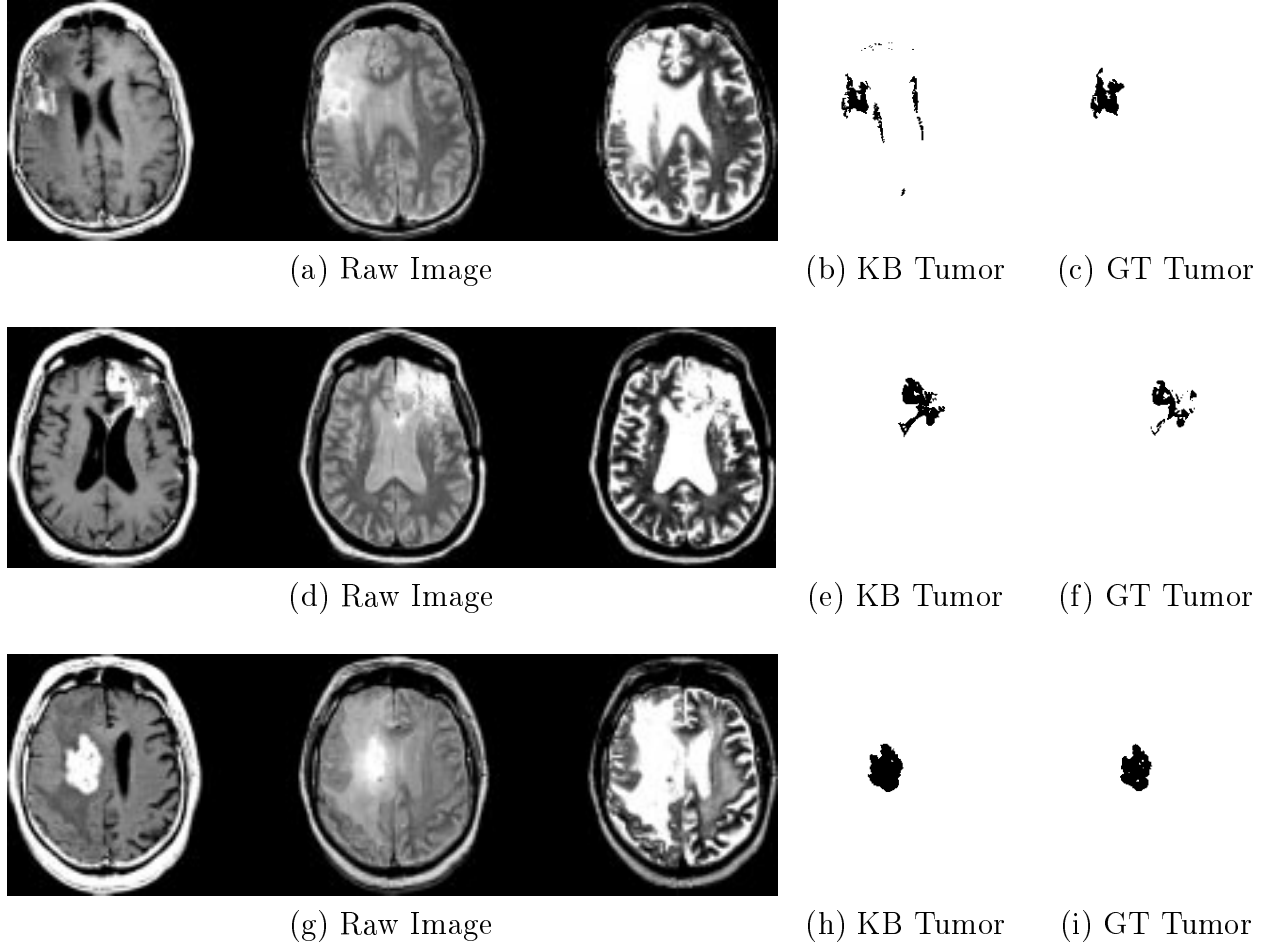

Figure 13: Comparison of Knowledge-Based Tumor Segmentation Vs. Ground Truth. Worst case (a-c), average case (d-f), and best case (g-i).

set.

5 Discussion

We have described a knowledge-based multi-spectral analysis tool that segments and labels glioblastoma-multiforme tumor. The guidance of the knowledge base gives this system additional power and flexibility by allowing unsupervised segmentation and classification decisions to be made through iterative/successive refinement. This is in contrast to most other multi-spectral efforts such as [8, 10, 12] which attempt to segment the entire brain image in one step, based on either statistical or (un)supervised classification methods.

The knowledge base was initially built with a general set of heuristics comparing the effects of different pulse sequences on different types of tissues, as shown in Table 2. This process is called “knowledge-engineering” as we had to decide which knowledge was most useful for the goal of tumor segmentation, followed by the process of implementing such information into a rule-based system. More importantly, the training set used was quite small - seventeen slices over three patients. Yet, the system performed well. A larger training set would most likely allow new and more effective trends and characteristics to be revealed. Thresholds used to handle a certain subset of the training set could be better generalized.

The slices processed had a relatively large thickness of 5mm. Thinner slices which exhibit a reduced partial-volume effect and allow better tissue contrast. While relying on feature space distributions, the system was developed using general tissue characteristics, such as those listed in Table 2, and relative relationships between tissues to avoid dependence upon specific feature-domain values. The particular slices were acquired with the same parameters, but gadolinium-enhancement has been found to be generally very robust in different protocols and thickness [48, 39]. Should acquisition parameter dependence become an issue, given a large enough training base across multiple parameters, the knowledge base could automatically adjust to a slice’s specific parameters since such information is easily included when processing starts. The patient volumes processed had received various degrees of treatment, including surgery, radiation and chemo-therapy both before and between scans. Yet, despite the changes these treatments can cause, such as demyelination of white matter, no modifications to the knowledge based system were necessary. Other approaches, like neural networks [49] or any sort of supervised method which is based on a specific set of training examples could have difficulties in dealing with slightly different imaging protocols and the effects of treatment.

As stated in the introduction, no method of quantitating tumor volumes is widely accepted and used in clinical practice [4]. A method by the Eastern Cooperative Oncology

group [5] approximates tumor area in the single MR slice with the largest contiguous, well-defined tumor evident. The longest tumor diameter is multiplied by its perpendicular to yield an area. Changes greater than 25% in the area of a tumor over time are used, in conjunction with visual observations, to classify tumor response to treatment into five categories from complete response (no measurable tumor left) to progression. This approach does not address full tumor volume, depends on the exact boundary choices, and the shape of the tumor [2, 5]. By itself, the approach can lead to inaccurate growth/shrinkage decisions [6].

The promise of the knowledge-based system as a useful tool is demonstrated by the successful performance of the system on the processed slices. The final KB segmentations compare well with radiologist-labeled “ground truth” images. The knowledge-based system also compared well with supervised kNN method, and was able to segment tumor without the need for (multiple) human-based ROI’s or post-processing, which make kNN clinically impractical. Further, we looked at removing extra-cranial pixels from kNN tumor segmentations and found that kNN then consistently underestimated the tumor size. Also with the extra-cranial pixels removed kNN makes 2 mistakes in following the trend shown in Figure 12 (a).

Future work includes addressing the problems noted in Section 4 to improve the system’s performance. The high number of false positives, which appear to be a matter of tumor boundaries, can be reduced by applying a final threshold in T1-space (the feature image used primarily by radiologists in determining final tumor boundaries). Our primary concern was losing as little ground truth tumor as possible. Expanding the training set to include more patients should expand the generalizability of the knowledge base. The next expected development in this system is to expand the processing range to all slices that intersect the brain cerebrum. Introducing new tumor types, such as lower grade gliomas will also be considered, as will complete labeling of all remaining tissues. Also, newer MRI systems may provide additional features, such as diffusion images or edge strength

to estimate tumor boundaries, which can be readily included into the knowledge base. The knowledge-base also allows straightforward expansion as new tools are found effective (perhaps edge detection on the tumor mask).

In conclusion, the knowledge-based system is a multi-spectral tool that shows promise in effectively segmenting glioblastoma-multiforme tumors without the need for human supervision. It has the potential of being a useful tool for segmenting tumor for therapy planning, and tracking tumor response. Lastly, the knowledge-based paradigm allows easy integration of new domain information and processing tools into the existing system when other types of pathology and MR data are considered.

Acknowledgements

This research was partially supported by a grant from the Whitaker foundation and a grant from the National Cancer Institute (CA59 425-01). Thanks to Dr. Mohan Vaidyanathan for his assistance in the ground truth work.

References

- [1] N. Leeds and E. Jackson, "Current imaging techniques for the evaluation of brain neoplasms," *Current Science*, vol. 6, pp. 254–261, 1994.
- [2] N. Laperrire and M. Berstein, "Radiotherapy for brain tumors," *CA - A Cancer Journal for Clinicians*, vol. 4, pp. 96–108, 1994.
- [3] R. Velthuizen, L. Hall, and L. Clarke, "Unsupervised fuzzy segmentation of 3D magnetic resonance brain images," in *Proceedings of the IS&T SPIE 1993 International Symposium on Electronic Images: Science & Technology*, vol. 1905, pp. 627–635, 1993. San Jose, CA, Jan 31-Feb 4.
- [4] R. Murtagh, S. Phuphanich, N. Imam, L. Clarke, M. Vaidyanathan, and *et.al.*, "Novel methods of evaluating the growth response patterns of treated brain tumors," *Cancer Control*, pp. 293–299, 1995.
- [5] L. Feun, "Double-blind randomized trial of the anti-progestational agent mifepristone in the treatment of unresectable meningioma, phase iii," Tech. Rep. SWOG-9005, University of South Florida, Tampa, Fl., Southwest Oncology Group, 1995.

- [6] L. Clarke, R. Velthuizen, M. Clark, G. Gaviria, L. Hall, D. Goldgof, and *et al*, “MRI measurement of brain tumor response: Comparison of visual metric and automatic segmentation.” Submitted to Magnetic Resonance Imaging, June 1997.
- [7] T. Taxt and A. Lundervold, “Multispectral analysis of the brain in magnetic resonance imaging,” in *IEEE Workshop on Biomedical Image Analysis*, pp. 33–42, 1994. Los Alamitos, CA, USA.
- [8] T. Taxt and A. Lundervold, “Multispectral analysis of the brain using magnetic resonance imaging,” *IEEE TMI*, vol. 13, pp. 470–481, September 1994.
- [9] M. Vannier, C. Speidel, and D. Rickmans, “Magnetic resonance imaging multispectral tissue classification,” *News Physiol Sci*, vol. 3, pp. 148–154, August 1988.
- [10] M. Vannier, R. Butterfield, D. Jordan, and *et al*, “Multispectral analysis of magnetic resonance images,” *Radiology*, vol. 154, pp. 221–224, January 1985.
- [11] R. Kikinis, M. Shenton, G. Gerig, and *et al*, “Routine quantitative analysis of brain and cerebrospinal fluid spaces with MR imaging,” *JMRI*, vol. 2, pp. 619–629, 1992.
- [12] G. Gerig, J. Martin, R. Kikinis, and *et al*, “Automating segmentation of dual-echo MR head data,” in *The 12th International Conference of Information Processing in Medical Imaging (IPMI 1991)*, 1991.
- [13] X. Li, S. Bhide, and M. Kabuka, “Labeling of MR brain images using boolean neural network,” *IEEE TMI*, vol. 15, no. 2, pp. 628–638, 1996.
- [14] E. Kischell, N. Kehtarnavaz, G. Hillman, H. Levin, M. Lilly, and T. Kent, “Classification of brain compartments and head injury lesions by neural networks applied to MRI,” *Neuroradiology*, vol. 37, pp. 535–541, 1995.
- [15] M. Özkan, B. Dawant, and R. Maciunas, “Neural-network-based segmentation of multimodal medical images: A comparative and prospective study,” *IEEE TMI*, vol. 12, pp. 534–545, September 1993.
- [16] G. Hillman, C. Chang, H. Ying, and *et al*, “Automatic system for brain MRI analysis using a novel combination of fuzzy rule-based and automatic clustering techniques,” in *Medical Imaging 1995: Image Processing*, pp. 16–25, SPIE, February 1995. San Diego, CA.
- [17] A. Namasivayam and L. Hall, “Integrating fuzzy rules into the fast, robust segmentation of magnetic resonance images,” in *New Frontiers in Fuzzy Logic and Soft Computing Biennial Conference of the North American Fuzzy Information Processing Society - NAFIPS 1996*, pp. 23–27, 1996. Piscataway, NJ.
- [18] W. Menhardt and K. Schmidt, “Computer vision on magnetic resonance images,” *Pattern Recognition Letters*, vol. 8, pp. 73–85, September 1988.
- [19] S. Dellepiane, G. Venturi, and G. Vernazza, “A fuzzy model for the processing and recognition of MR pathological images,” in *IPMI 1991*, pp. 444–457, 1991.
- [20] M. Kamber, R. Shingal, D. Collins, G. Francis, and A. Evans, “Model-based 3D segmentation of multiple sclerosis lesions in magnetic resonance brain images,” *IEEE TMI*, vol. 14, no. 3, pp. 442–453, 1995.

- [21] C. Li, D. Goldgof, and L. Hall, "Automatic segmentation and tissue labeling of MR brain images," *IEEE TMI*, vol. 12, pp. 740–750, December 1993.
- [22] M. Clark, L. Hall, C. Li, and D. Goldgof, "Knowledge based (re-)clustering," in *Proceedings of the 12th IAPR International Conference on Pattern Recognition*, pp. 245–250, 1994. Jerusalem, Israel.
- [23] M. Clark, L. Hall, D. Goldgof, and *et al*, "MRI segmentation using fuzzy clustering techniques: Integrating knowledge," *IEEE Engineering in Medicine and Biology*, vol. 13, no. 5, pp. 730–742, 1994.
- [24] L. Clarke, R. Velthuizen, M. Camacho, J. Heine, M. Vaydianathan, L. Hall, R. Thatcher, and M. Silbiger, "MRI segmentation: Methods and applications," *Magnetic Resonance Imaging*, vol. 12, no. 3, pp. 343–368, 1995.
- [25] R. Cannon, J. Dave, and J. Bezdek, "Efficient implementation of the fuzzy c-mean clustering algorithms," *IEEE Transactions on Pattern Analysis and Machine Intelligence*, vol. 8, no. 2, pp. 248–255, 1986.
- [26] L. Hall, A. Bensaid, L. Clarke, and *et al*, "A comparison of neural network and fuzzy clustering techniques in segmenting magnetic resonance images of the brain," *IEEE Transactions on Neural Networks*, vol. 3, no. 5, pp. 672–682, 1992.
- [27] G. Riley, "Version 4.3 CLIPS reference manual," Tech. Rep. JSC-22948, Artificial Intelligence Section, Lyndon B. Johnson Space Center, 1989.
- [28] J. Giarratano and G. Riley, *Expert Systems: Principles and Programming*. Boston: PWS Publishing, second ed., 1994.
- [29] R. Novelline and L. Squire, *Living Anatomy*. Hanley and Belfus, 1987.
- [30] H. Schnitzlein and F. R. Murtaugh, *Imaging Anatomy of the Head and Spine: A Photographic Color Atlas of MRI, CT, Gross, and Microscopic Anatomy in Axial, Coronal, and Sagittal Planes*. Baltimore: Urban & Schwarzenberg, second ed., 1990.
- [31] R. Price and *et al*, "Quality assurance methods and phantoms for magnetic resonance imaging: Report of AAPM nuclear magnetic resonance Task Group No. 1," *Medical Physics*, vol. 17, no. 2, pp. 287–295, 1990.
- [32] T. Taxt, A. Lundervold, B. Fuglaas, H. Lien, and V. Abeler, "Multispectral analysis of uterine corpus tumors in magnetic resonance imaging," *Magnetic Resonance in Medicine*, vol. 23, pp. 55–76, 1992.
- [33] R. B. Lufkin, *The MRI Manual*. Year Book Medical Publishers, Inc., 1990.
- [34] T. C. Farrar, *An Introduction to Pulse NMR Spectroscopy*. Farragut Press, 1987.
- [35] D. D. Stark and J. William G. Bradley, *Magnetic Resonance Imaging, Second Ed., Volume One*. Mosby Year Book, 1992.
- [36] C. Li, "Knowledge based classification and tissue labeling of magnetic resonance images of the brain," Master's thesis, University of South Florida, 1993.

- [37] A. Jain, *Fundamentals of Digital Image Processing*. Englewood Cliffs, NJ: Prentice Hall, 1989.
- [38] P. Bottomley, T. Foster, R. Argersinger, and L. Pfeiffer, "A review of normal tissue hydrogen NMR relaxation times and relaxation mechanisms from 1-100 MHz: Dependency on tissue type, NMR frequency, temperature, species, excision and age," *Medical Physics*, vol. 11, pp. 425-448, 1984.
- [39] R. Hendrick and E. Haacke, "Basic physics of MR contrast agents and maximization of image contrast," *JMRI*, vol. 3, no. 1, pp. 137-148, 1993.
- [40] R. Jain, R. Kasturi, and B. Schunck, *Machine Vision*. McGraw-Hill, Inc., 1995.
- [41] R. Velthuizen and L. Clarke, "An interface for validation of MR image segmentations," in *Proceedings of the 16th Annual International Conference of the IEEE Engineering in Medicine and Biology Society*, pp. 547-548, 1994.
- [42] R. Galloway, R. Maciunas, and A. Failing, "Factors affecting perceived tumor volumes in magnetic resonance imaging," *Annals of Biomedical Engineering*, vol. 21, pp. 367-375, 1993.
- [43] F. Murtaugh, "Discussions held with Dr. F. Reed Murtaugh, M.D., Dept. of Radiology, University of South Florida," October, 22 1997.
- [44] M. Vaidyanathan, L. Clarke, R. Velthuizen, S. Phuphanich, A. Bensaid, L. Hall, J. Bezdek, H. Greenberg, A. Trotti, and M. Silbiger, "Comparison of supervised MRI segmentation methods for tumor volume determination during therapy," *Magnetic Resonance Imaging*, vol. 13, no. 5, pp. 719-728, 1995.
- [45] B. Dasarthy, *Nearest Neighbor (NN) Norms: NN Pattern Classification Techniques*. IEEE Computer Society Press, Los Alamitos, Ca., 1991.
- [46] M. Vaidyanathan, L. Clarke, C. Heidman, R. Velthuizen, and L. Hall, "Normal brain volume measurement using multispectral MRI segmentation," *Magnetic Resonance Imaging*, vol. 15, no. 1, pp. 87-97, 1997.
- [47] M. Vaidyanathan, R. Velthuizen, P. Venugopal, and L. Clarke, "Tumor volume measurements using supervised and semi-supervised MRI segmentation methods," in *Artificial Neural Networks in Engineering - Proceedings (ANNIE 1994)*, vol. 4, pp. 629-637, 1994.
- [48] R. Bronen and G. Sze, "Magnetic resonance imaging contrast agents: Theory and application to the central nervous system," *Journal of Neurosurgery*, vol. 73, pp. 820-839, 1990.
- [49] S. Amartur, D. Piriano, and Y. Takefuji, "Optimization neural networks for the segmentation of magnetic resonance images," *IEEE TMI*, vol. 11, pp. 215-221, June 1992.